

FIG. 1A

Portable Data/Video Processing Unit

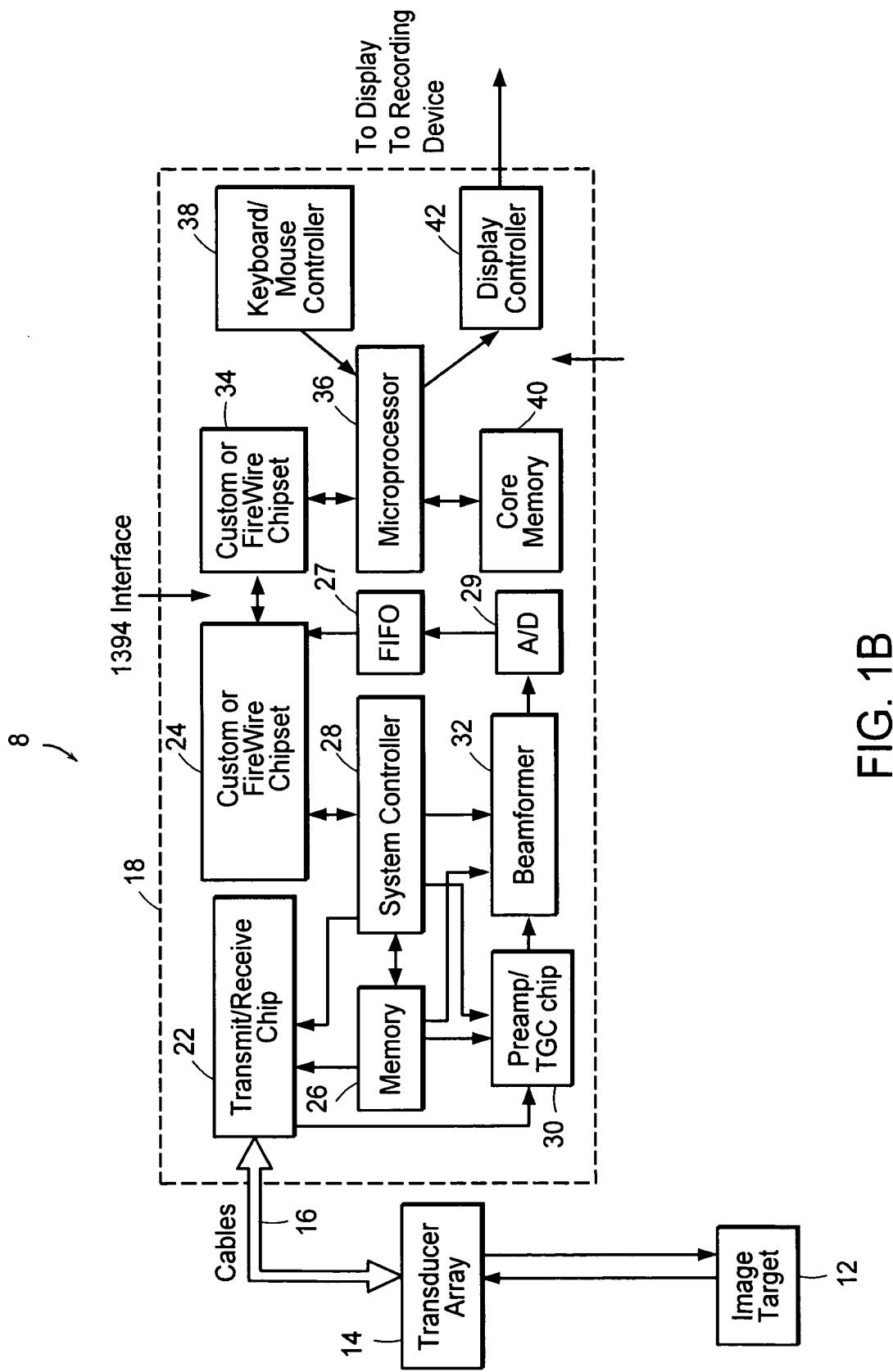

FIG. 1B



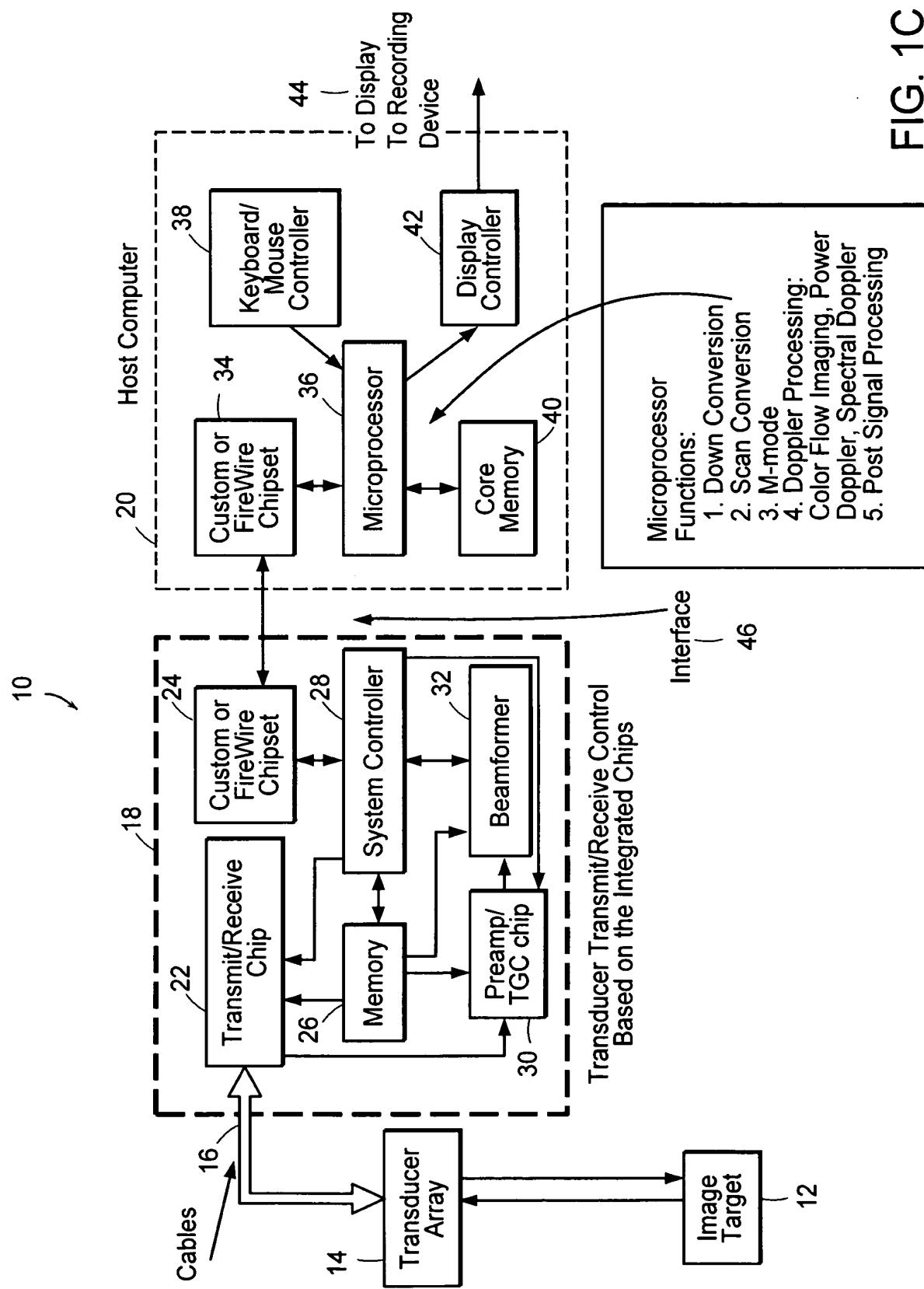

**FIG. 1C**



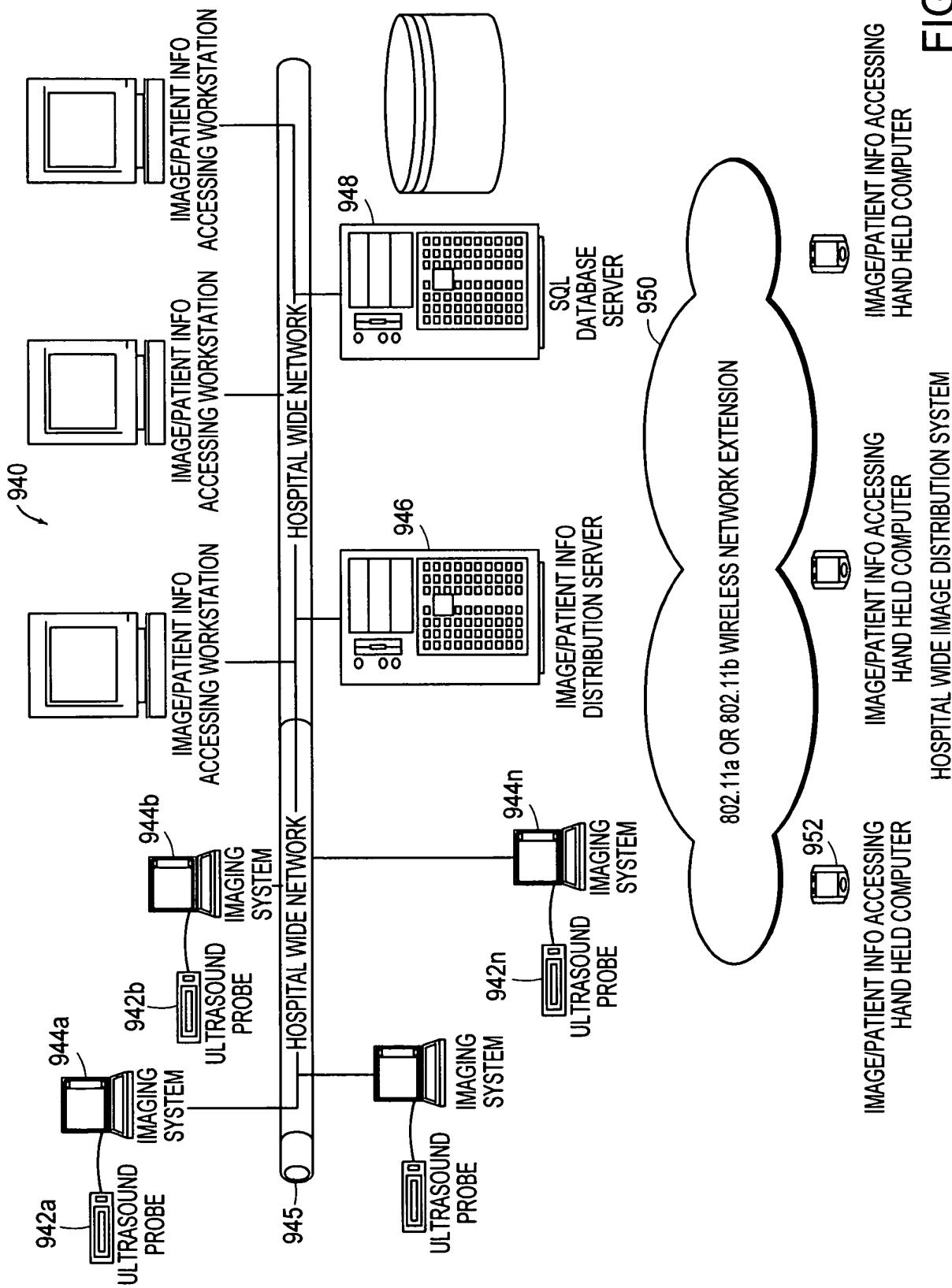

5/23



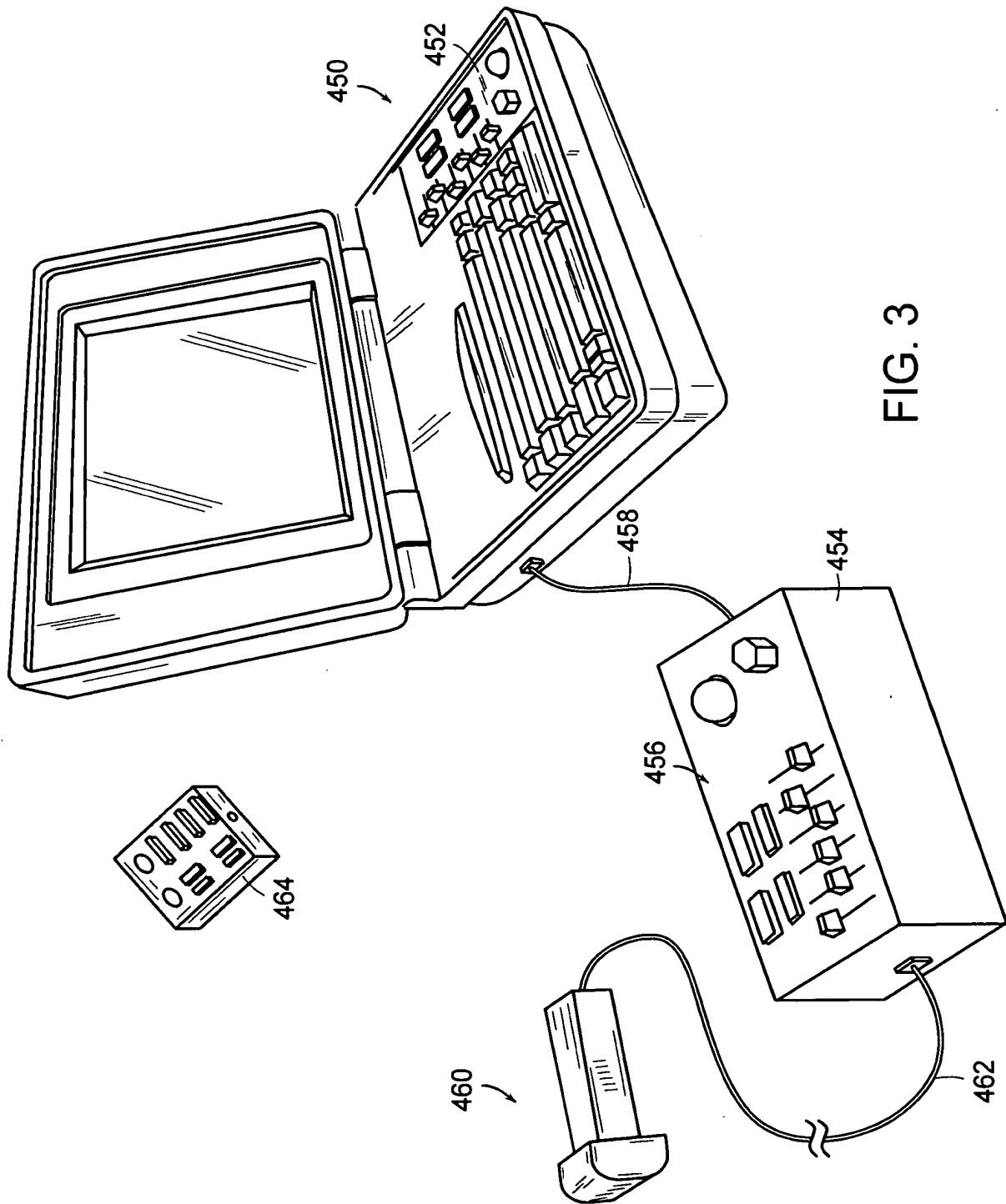

6/23

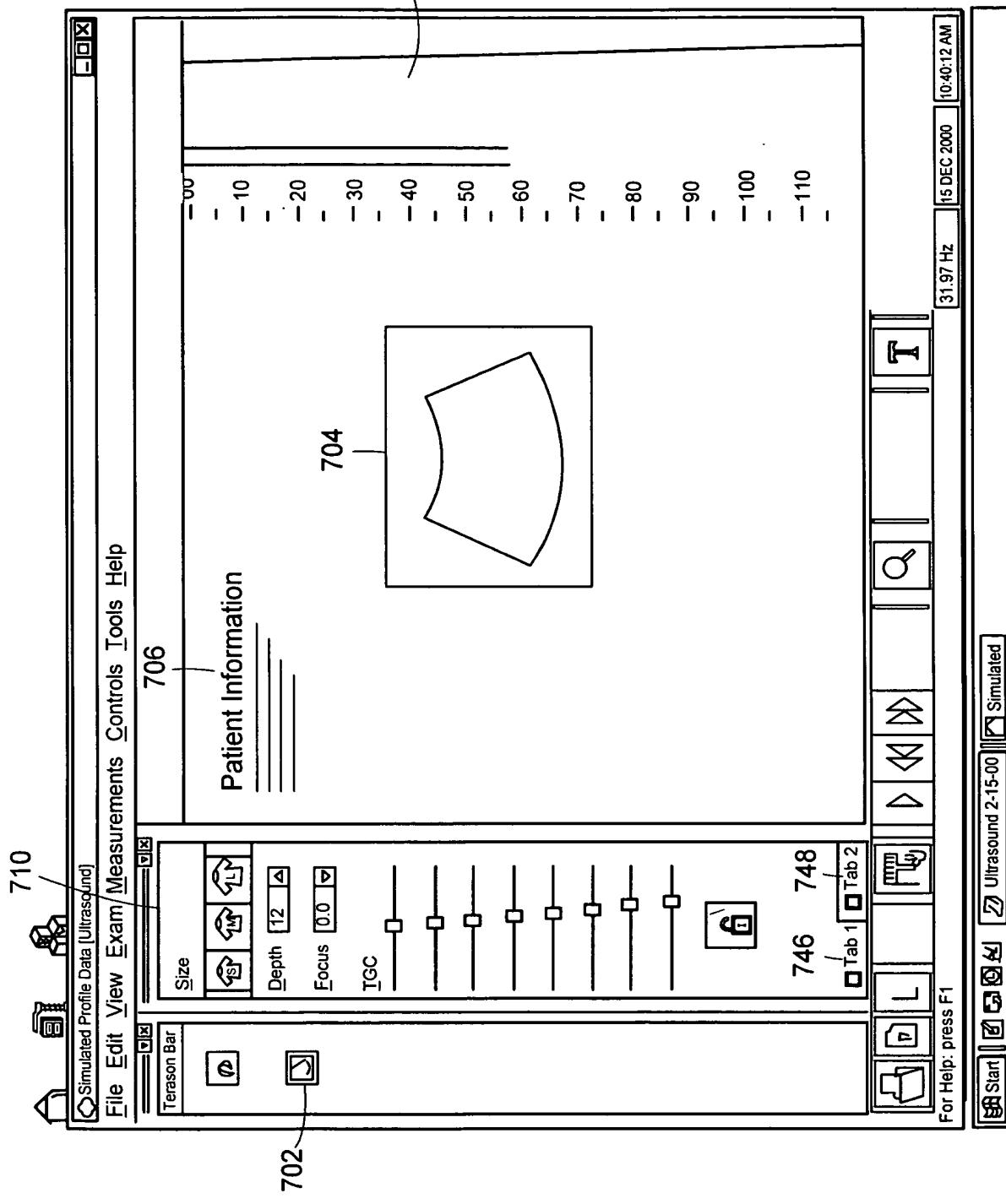

FIG. 4

7/23

**Apical Four-Chamber Duplex or Triplex Tissue Doppler Imaging**



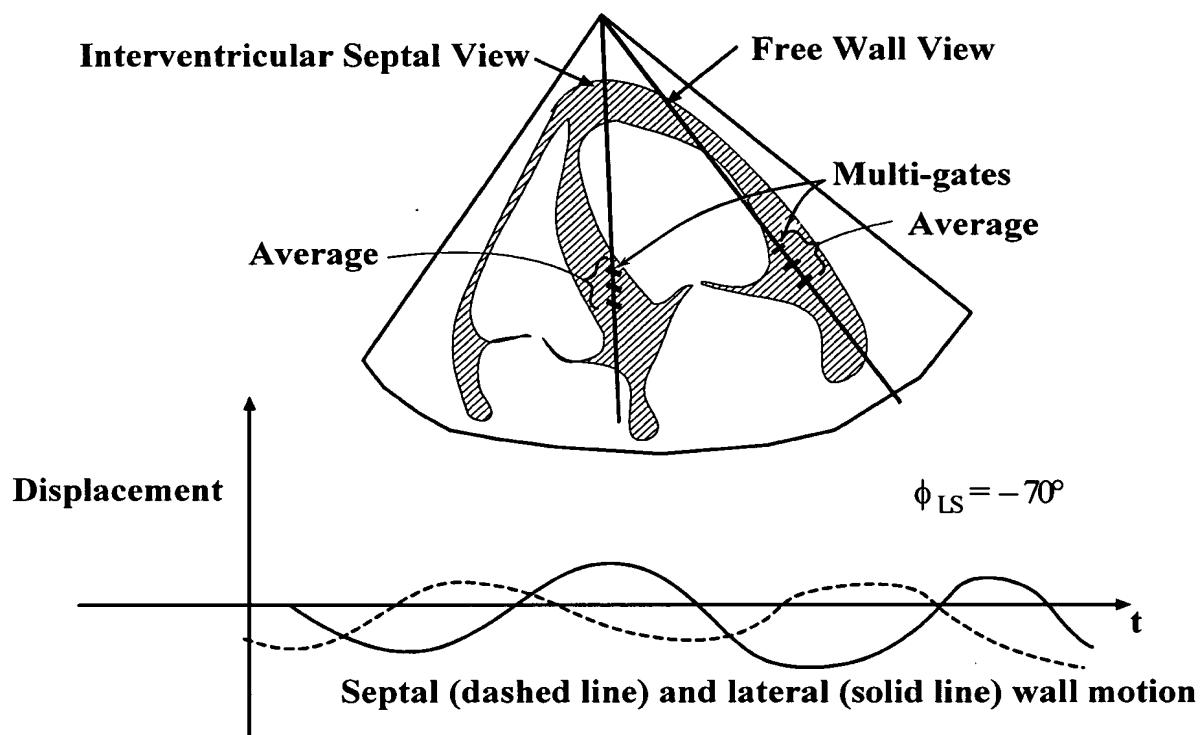

**FIG. 5**

8/23

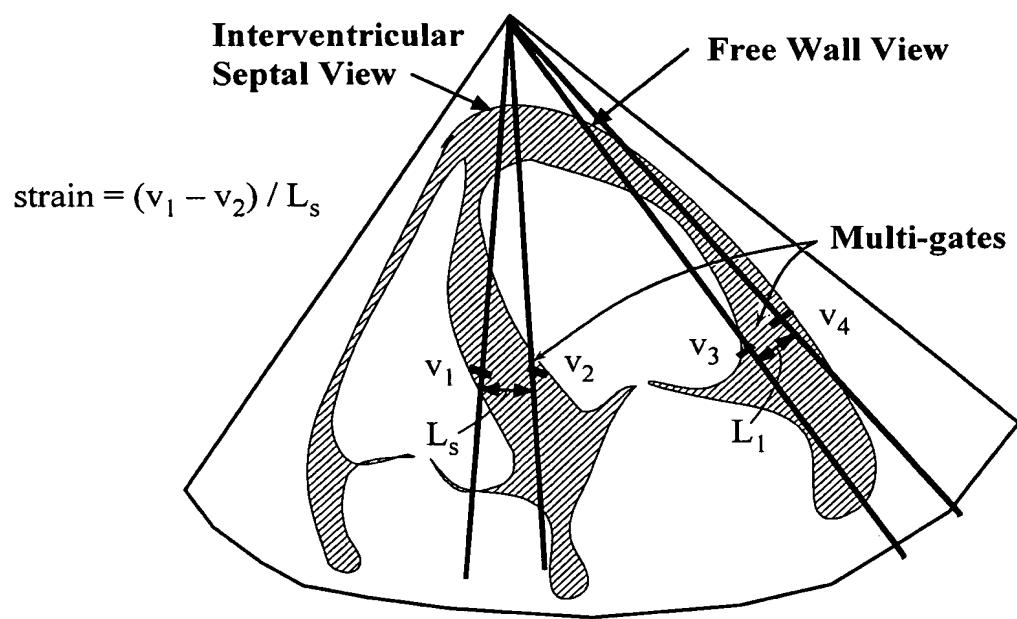

FIG. 6

9/23



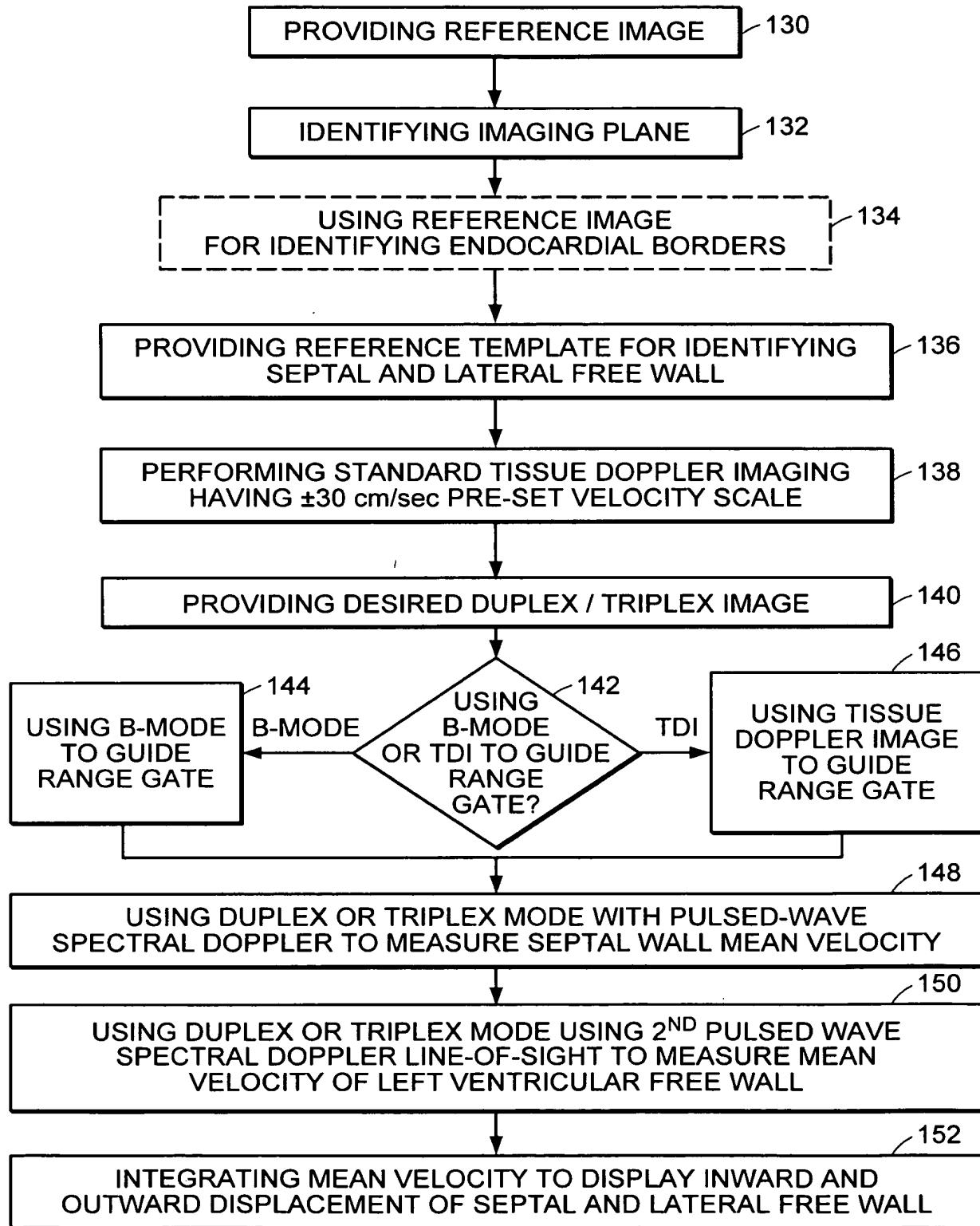

**FIG. 7**

Docket No.: 301496.3003-100  
Inventors: Xingbai He *et al.*  
Title: Wall Motion Analyzer  
**REPLACEMENT SHEET**

10/23



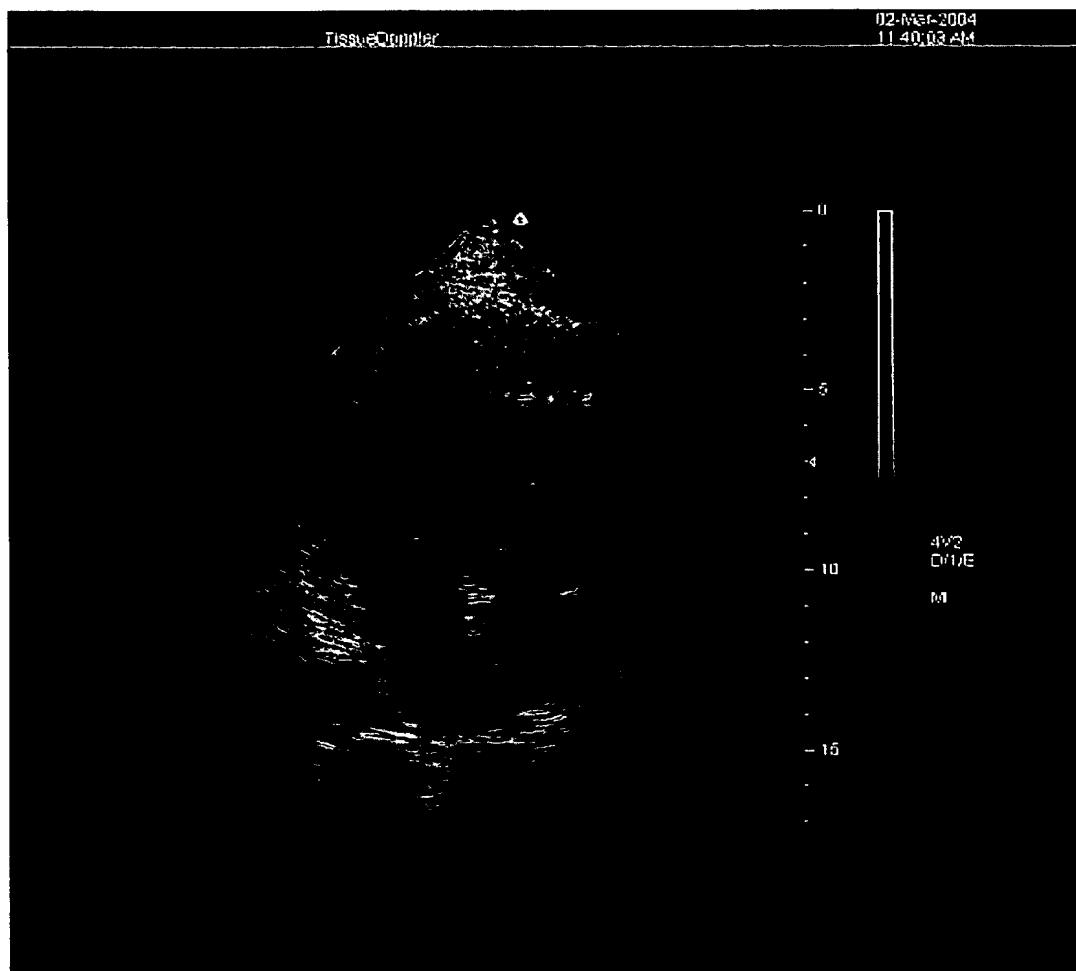

**FIG. 8**

11/23

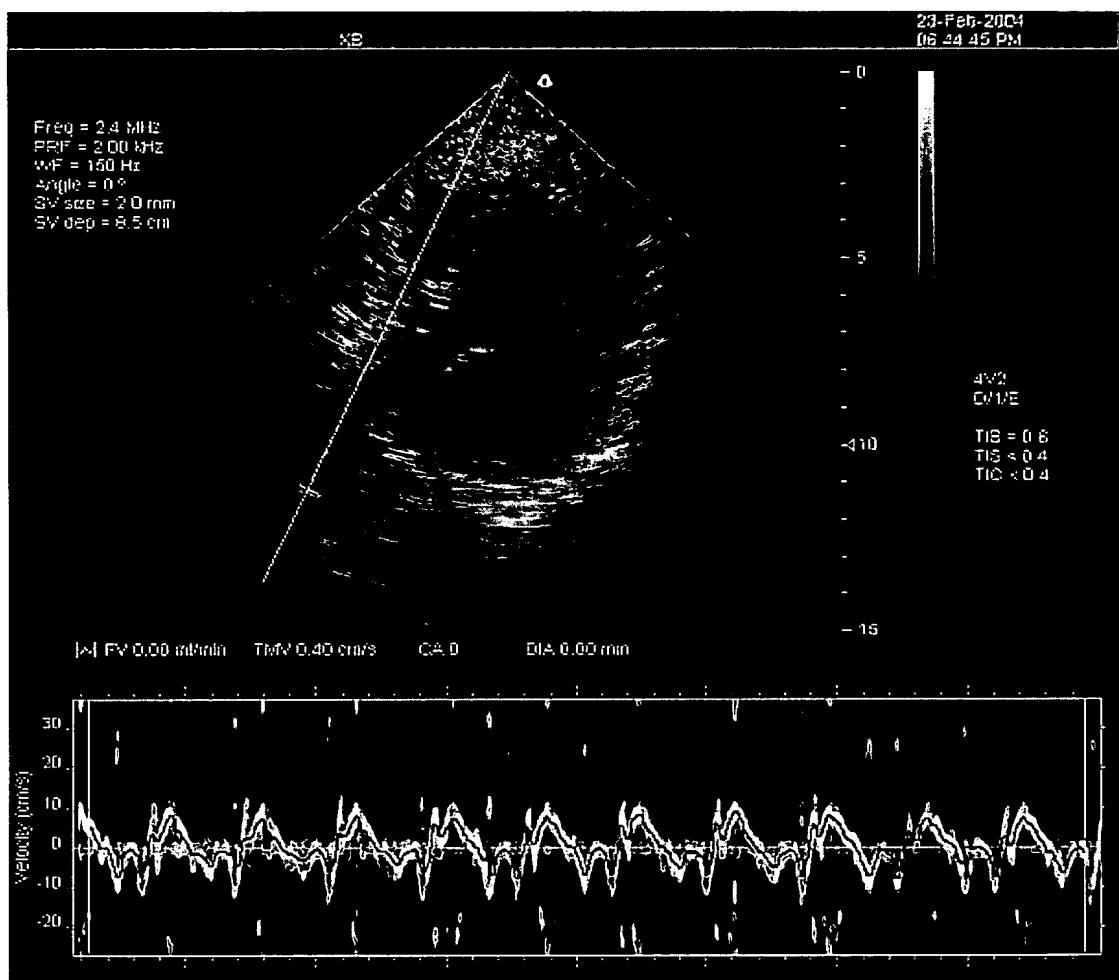

FIG. 9

12/23

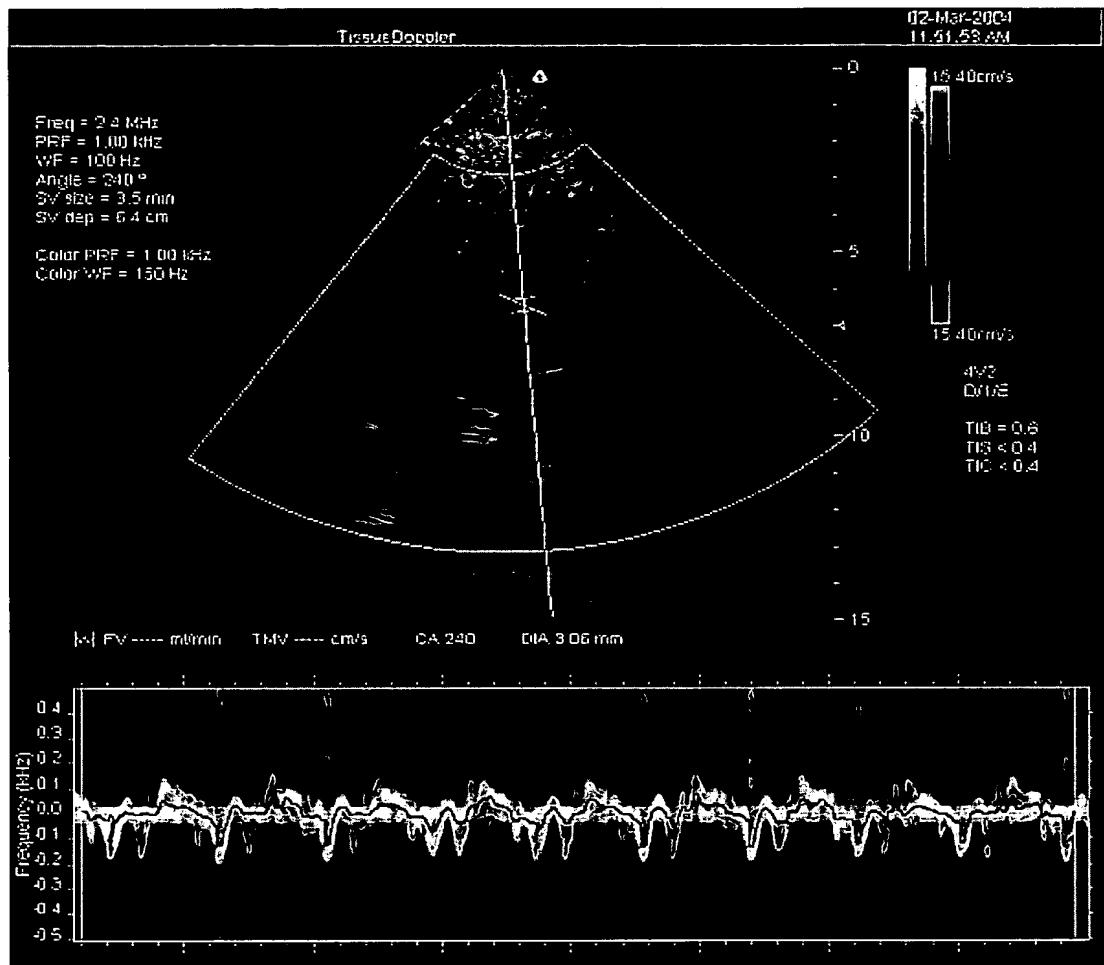

FIG. 10

13/23

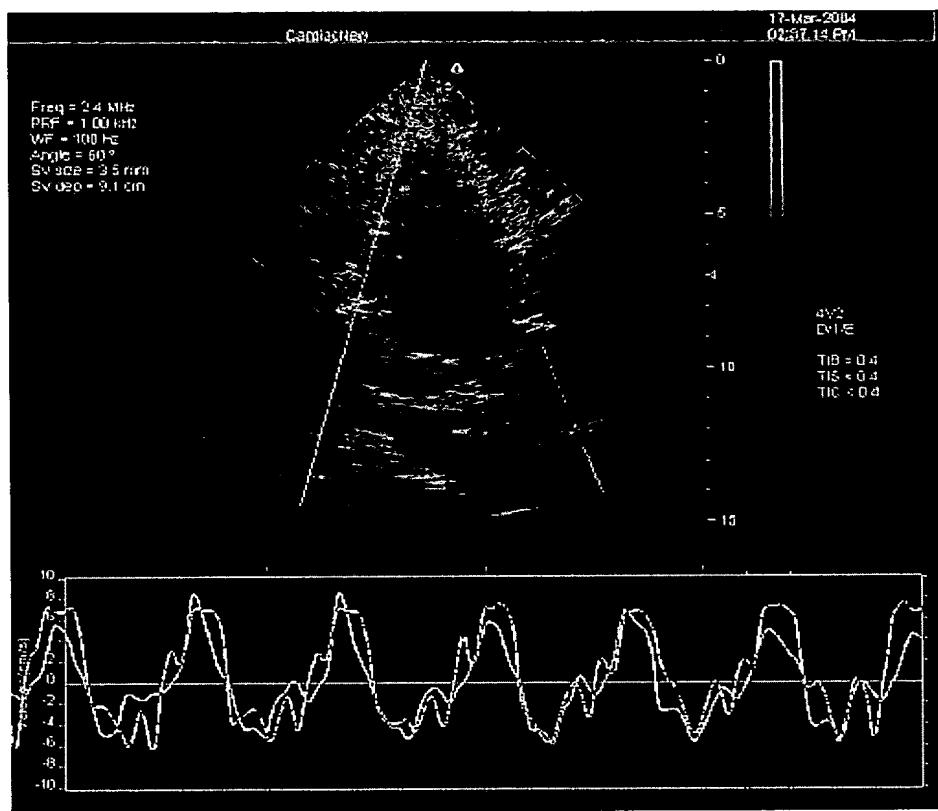

FIG. 11A

14/23



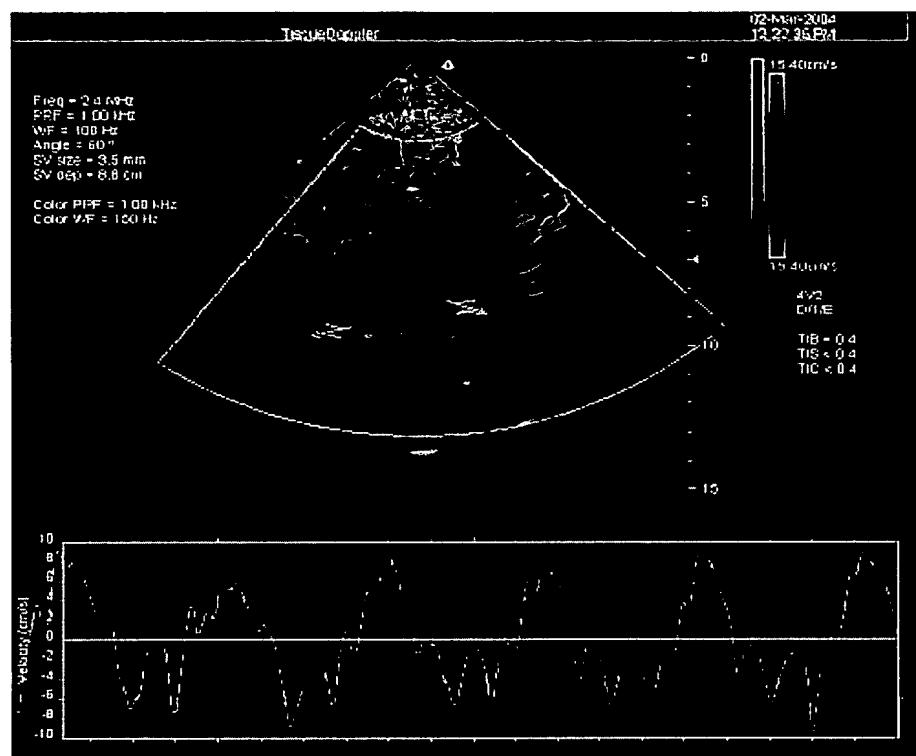

**FIG. 11B**

15/23

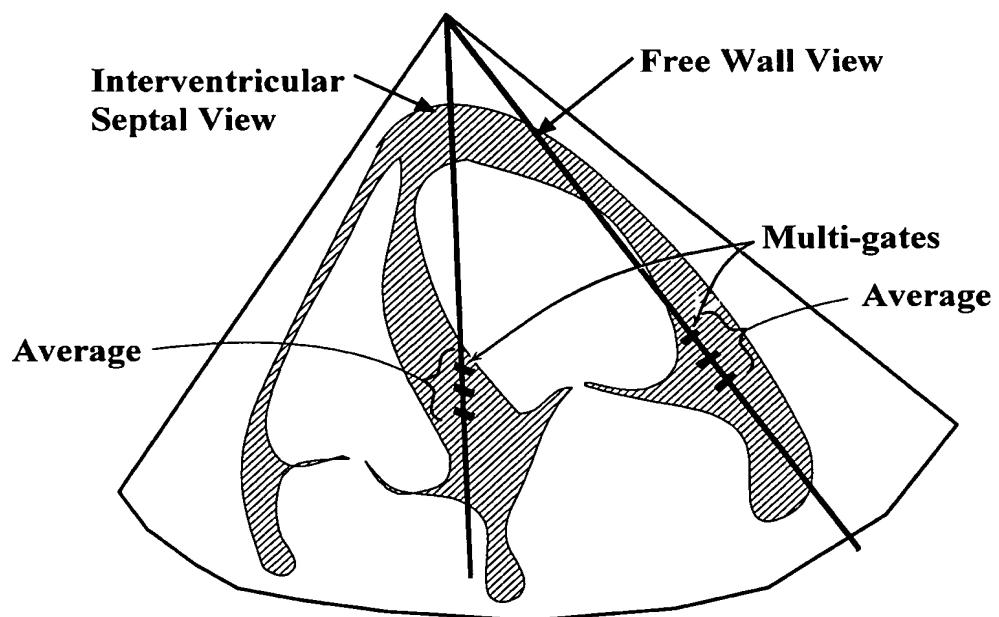

FIG. 12

16/23

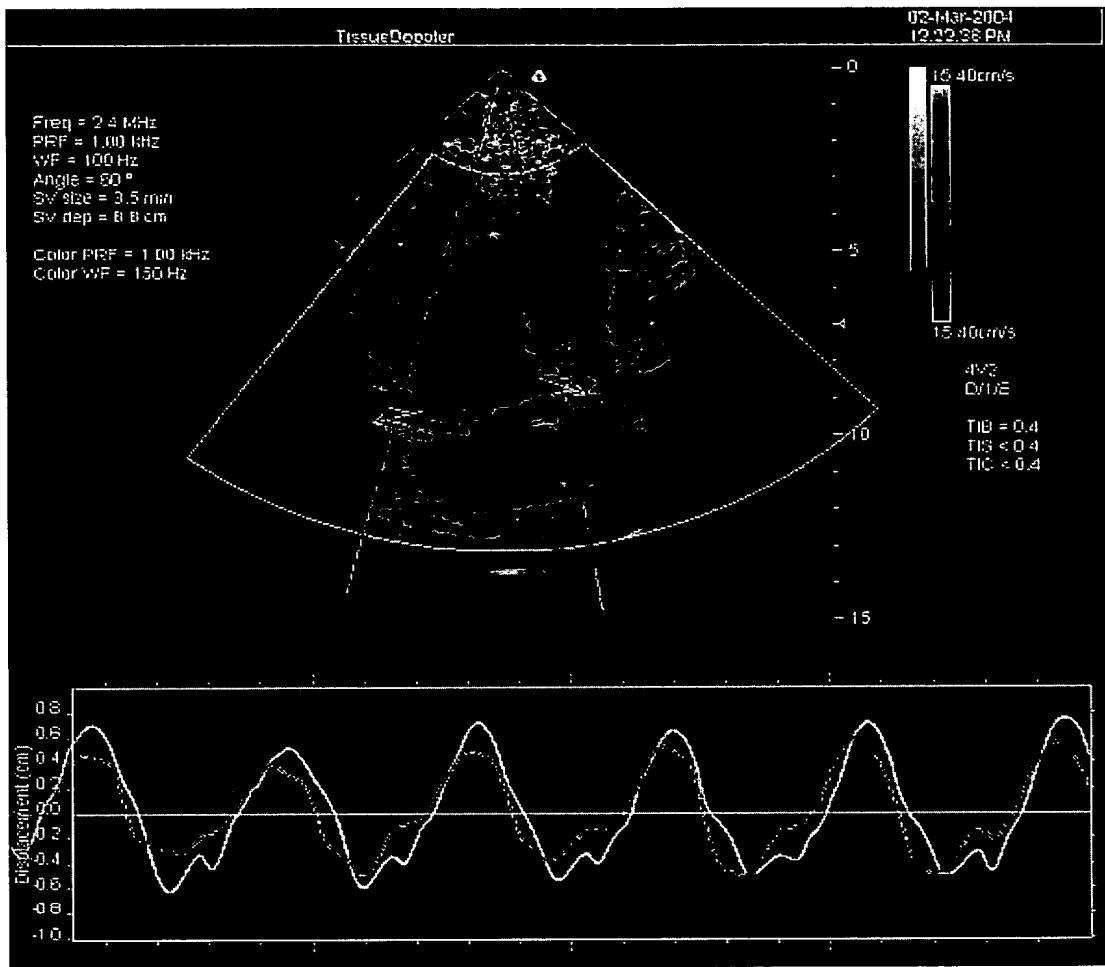

FIG. 13A

17/23

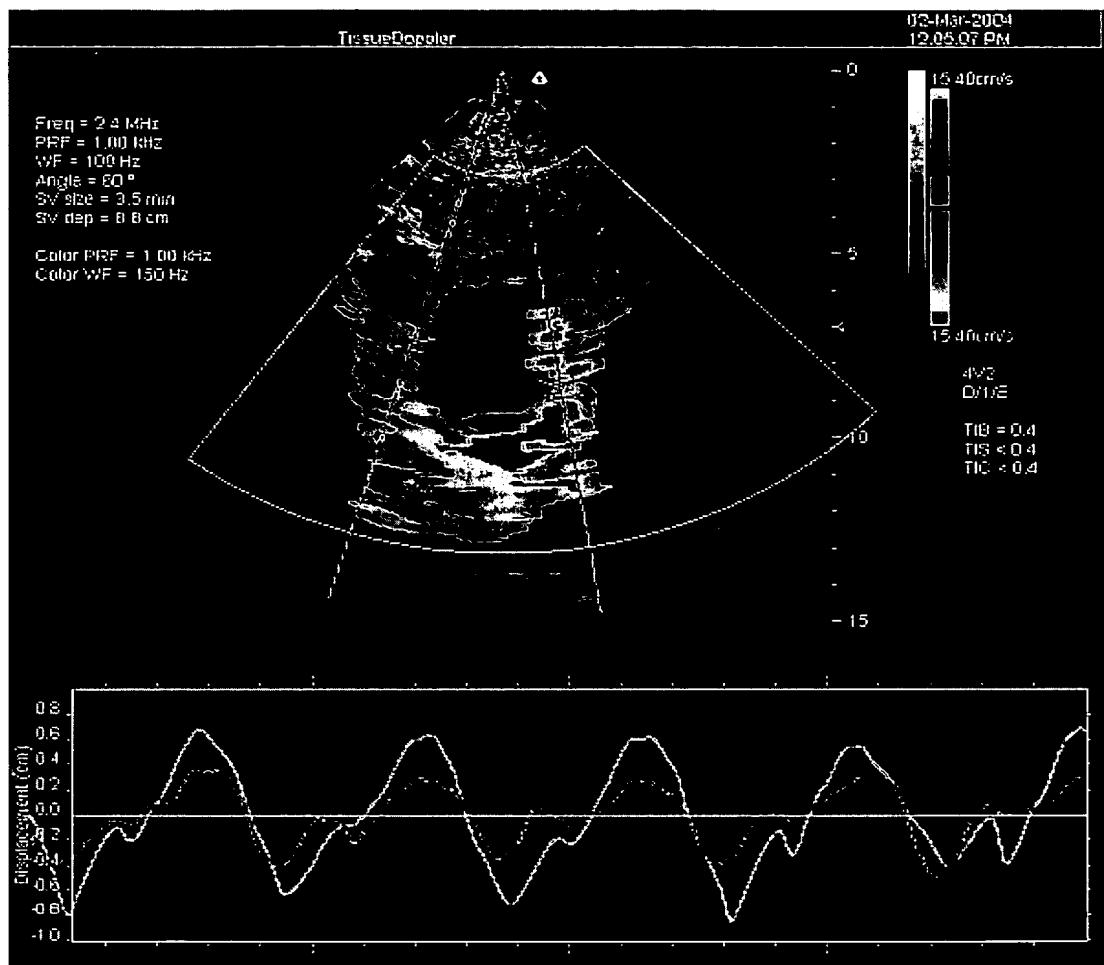

FIG. 13B

18/23

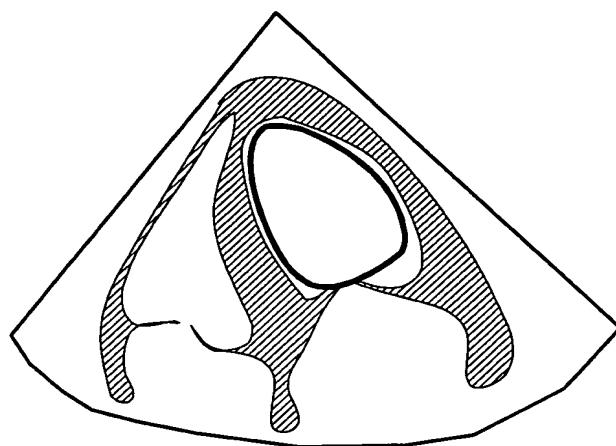

**FIG. 14**



**FIG. 15**

19/23



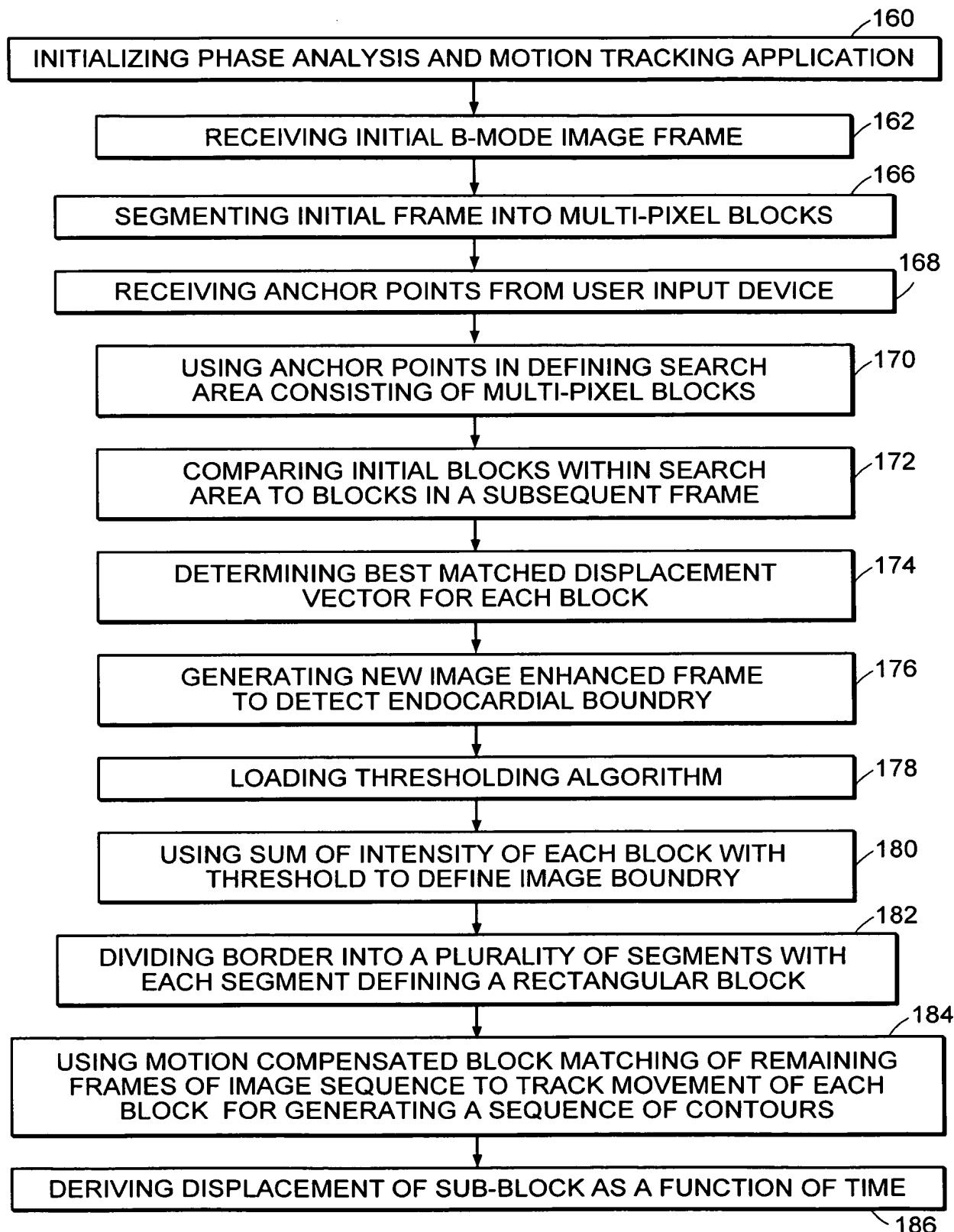

**FIG. 16**

20/23



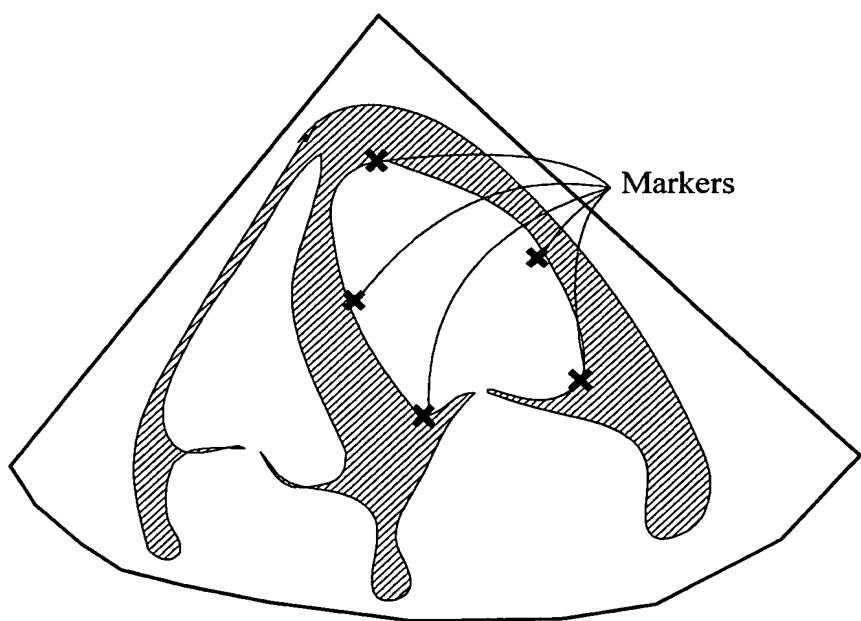

**FIG. 17**

21/23

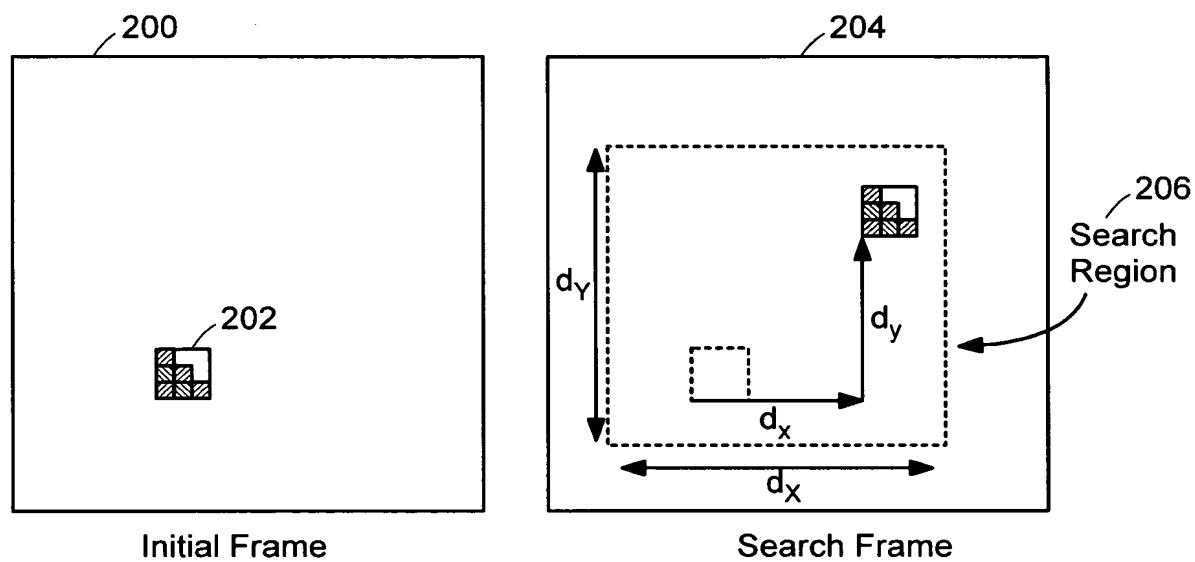

FIG. 18

22/23

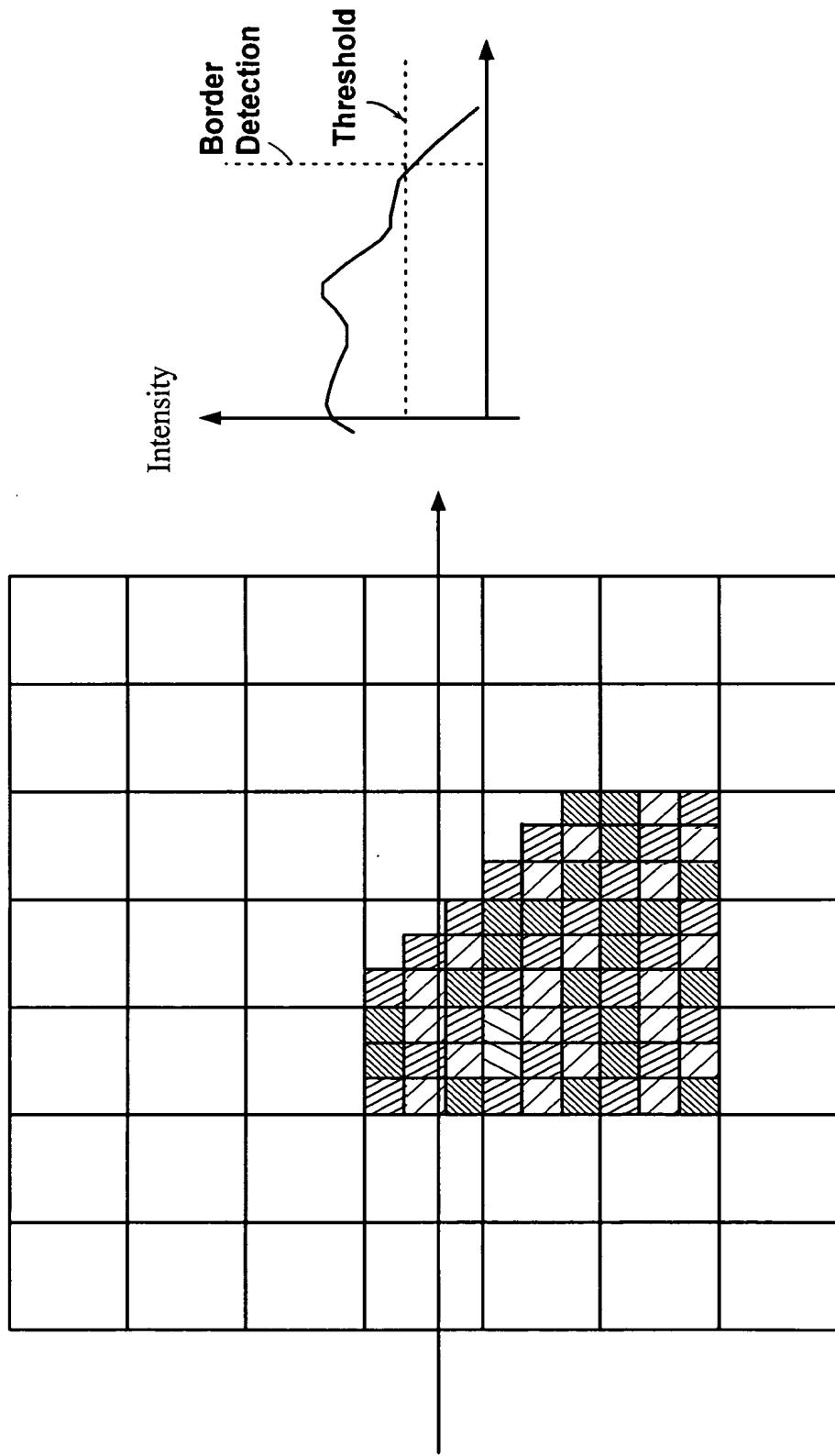

FIG. 19

23/23

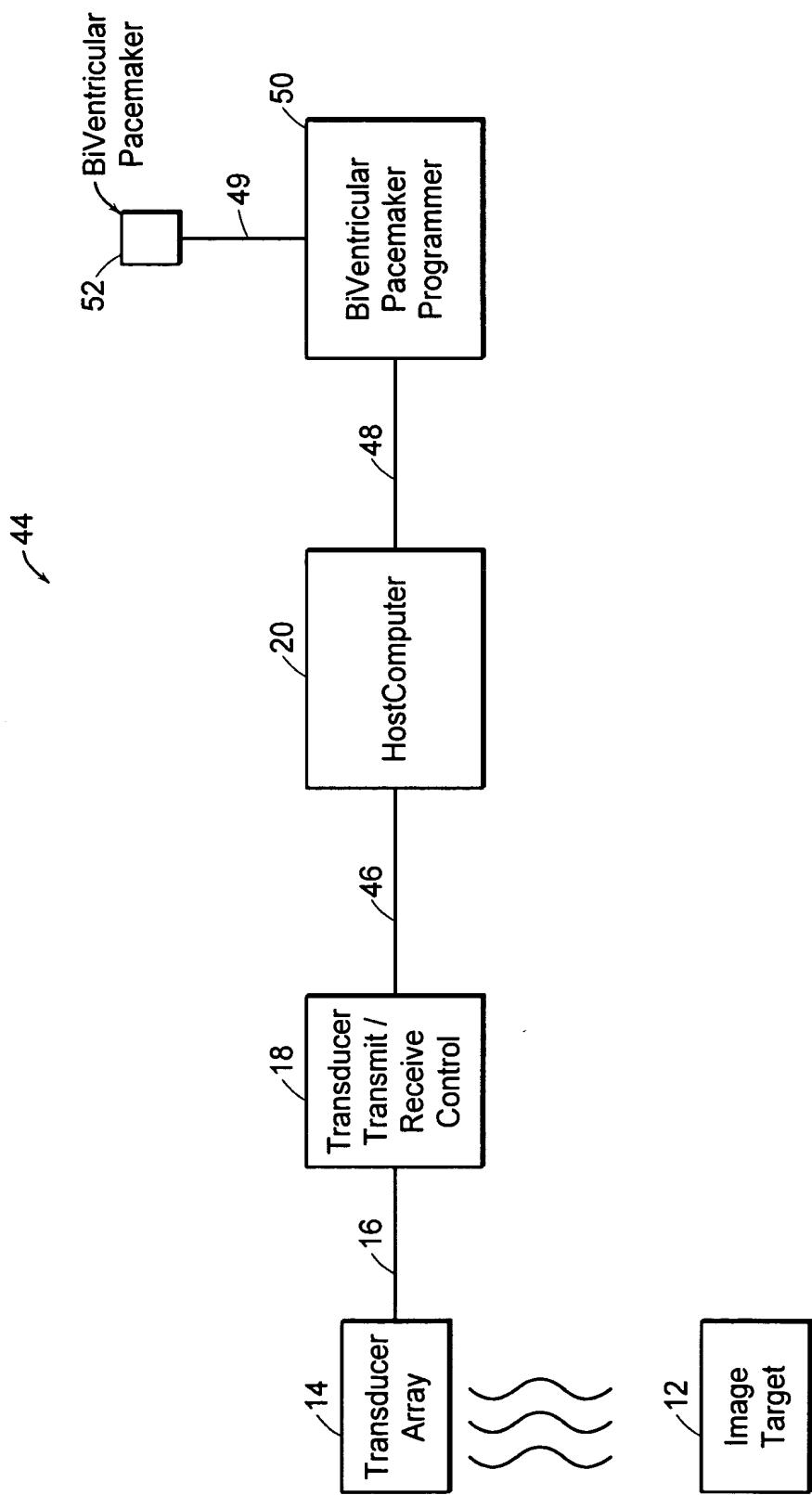

FIG. 20